



ASIDE Case Reports



Case Report

Bone Marrow Necrosis in A Male Patient with Anti-Phospholipid Syndrome: A Case Report with Literature Review

Maram Badra¹, Mina Soryal¹, Malak A. Hassan^{2,*}, Nooran Soror¹, Ahmed Hisham Abdulfattah³, Dalia Ahmed Nafea¹

1-Department of Internal Medicine, Faculty of Medicine, Alexandria University, Alexandria, Egypt

2-Faculty of Medicine, Alexandria University, Alexandria, Egypt

3-Department of Clinical Pathology, Faculty of Medicine, Alexandria University, Alexandria, Egypt

ARTICLE INFO

Article history:

Received 27 May 2025

Received in revised form 19 Jul. 2025

Accepted 27 Jul. 2025

Published 17 Aug. 2025

Keywords:

anti-phospholipid syndrome

bone marrow necrosis

case report

ABSTRACT

Anti-phospholipid syndrome (APS) is a systemic autoimmune disease causing arterial and venous thrombosis, leading to macrovascular and microvascular complications. Bone marrow necrosis (BMN) is defined as the death of hematopoietic tissue and the loss of fat cells in a bone marrow biopsy. BMN is typically associated with a poor prognosis, with most patients dying within weeks. We present a case of BMN in a 32-year-old male patient with APS admitted to our hospital. The patient presented with bilateral non-healing leg ulcers and bilateral lower limb edema. The findings of the duplex ultrasound were consistent with old bilateral deep vein thromboses in the calves. The presence of acute kidney injury and proteinuria prompted a renal biopsy, which revealed chronic thrombotic microangiopathy. Bone marrow biopsy revealed BMN. Unfortunately, the patient did not respond to immunosuppressive treatment and passed away due to septic shock. The unique features in the patient's presentation, combined with the availability of extensive data on the patient's history and investigations, further enhance its significance. It is not possible to establish a cause-and-effect relationship or draw conclusive findings from this case report alone. More case reports from clinicians who come across BMN in patients with APS are needed to broaden our understanding of the pathogenesis, presentation, management, and outcomes.

1. Introduction

Anti-phospholipid syndrome (APS) is a systemic autoimmune disease causing arterial and venous thrombosis, leading to macrovascular and microvascular complications [1, 2]. Notably, APS also leads to pregnancy morbidity, including spontaneous abortions, preeclampsia, fetal distress, and placental insufficiency [3]. The estimated prevalence of APS is 40 to 50 cases per 100,000 people [4]. This syndrome is well-known for being more prevalent among females, with a female: male ratio of 3.5:1 [2]. The pathogenesis is primarily mediated by auto-antibodies – namely, lupus anticoagulant, anti-cardiolipin, and/or anti- β 2GPI antibodies [3]. The etiology may be primary isolated APS or secondary to another autoimmune disease, most commonly systemic lupus erythematosus (SLE) [3]. APS diagnosis requires the presence of clinical evidence of thrombosis or pregnancy morbidity, as well as laboratory evidence of persistently elevated titers of the previously mentioned antibodies [5]. Although thrombosis can occur anywhere, deep vein thrombosis (DVT) of the lower limbs is the most common presentation of venous thrombi [3]. Cerebral venous thrombosis is

another less common manifestation [4]. Arterial thrombosis most commonly presents as transient ischemic attacks (TIAs) and ischemic strokes [3, 4]. In addition, manifestations of microvascular thrombosis can also occur, most commonly affecting the skin and the kidneys [4]. Management is primarily focused on preventing thrombosis [6]. Primary prevention with low-dose aspirin is recommended for patients with a high-risk antiphospholipid profile [7]. Secondary prevention in patients with APS and a history of venous thrombosis typically involves the use of warfarin or direct oral anticoagulants (DOACs) [7]. Meanwhile, in accordance with the recommendations of the 16th International Congress on Antiphospholipid Antibodies, secondary prevention in patients with APS and a history of arterial thrombosis is either low-dose aspirin plus standard-intensity warfarin (INR range, 2 to 3) or warfarin at an INR > 3 [7]. The use of DOACs is typically limited to those who can't tolerate warfarin or those with features of low-risk disease [7].

Bone marrow necrosis (BMN) is defined as the death of hematopoietic tissue and the loss of fat cells on bone marrow biopsy [8]. This rare entity is not only easily overlooked, but it must also be carefully distinguished from other bone marrow pathologies [8]. Underlying etiologies of BMN include hematological malignancies, infections, sickle cell disease, disseminated intravascular coagulation (DIC), and radiation [9, 8, 10]. Although the exact pathogenesis remains poorly understood, it is hypothesized that thrombi or emboli leading to hypoxemia is the mechanism underlying BMN [9, 8]. The clinical manifestations associated with BMN include bone pain,

*Corresponding author: Malak A. Hassan, Faculty of Medicine, Alexandria University, Egypt. Email: malakhassan786@gmail.com

Published by the American Society for Inclusion, Diversity, and Equity in Healthcare (ASIDE). ISSN (Print) 3066-7224, ISSN (Online) 3066-7232 – see front matter © 2025 The Author(s). This work is licensed under a Creative Commons Attribution 4.0 International License. Hosted by ASIDE Journals.

Citation: Hassan M, Badra M, Soryal M, Soror N, Abdulfattah AH, Nafea DA. Bone Marrow Necrosis in A Male Patient with Anti-Phospholipid Syndrome: A Case Report with Literature Review. ASIDE Case Reports. 2025;2(1):6-10. doi:10.71079/ASIDE.CR.081725124

fever, and cytopenias – all of which are non-specific, further complicating diagnosis [8]. BMN is typically associated with a poor prognosis, with most patients dying within weeks [11, 9, 8].

BMN is an exceedingly rare complication of APS, with only two previously reported cases in the literature [12, 13]. We present a case of BMN encountered in a male patient with APS at our hospital.

2. Case presentation

A 32-year-old male patient presented with a two-month history of recurring attacks of fever, headache, and easy fatigability. As well as a one-month history of hypertension and bilateral painful non-healing leg ulcers. His medical history revealed left calf DVT, pulmonary embolism, and myocardial infarction three years prior to presentation. At that time, the patient was started on warfarin for a few months, then shifted to apixaban. Two months later, he developed recurrent left calf DVT two years before presentation, then bilateral calf DVTs one year prior to presentation. His past medical history was otherwise unremarkable. He has a positive family history featuring a father who developed DVT, and a sister who experienced DVT and an abortion, neither of whom was tested for APS or other autoimmune conditions. Upon presentation, physical examination revealed bilateral lower limb edema and bilateral leg ulcers. The ulcers were irregular, non-bleeding, with well-defined borders, and located in the gaiter area. Laboratory investigations at the time of admission revealed normocytic normochromic anemia, thrombocytopenia, and acute kidney injury (AKI). TTP was excluded based on normal bilirubin levels, normal LDH levels, a normal reticulocyte count, and the absence of schistocytes in the peripheral blood. More details on the lab investigations at the time of admission can be found in (Table 1) and (Table 2).

Consequently, ultrasound abdomen and pelvis revealed an enlarged right lobe of liver measuring 18 cm with an echogenic pattern. Additionally, bilateral grade I nephropathy was detected. The nephrology unit recommended renal biopsy, which showed chronic thrombotic microangiopathy (CTMA), characterized by arteriolar thrombosis with marked mucinous intimal degeneration and fibrinoid necrosis. One glomerulus exhibited global necrosis, diffuse moderate interstitial fibrosis, and tubular atrophy of 40%. Diffuse moderate acute tubular necrosis with RBC casts was also observed.

Furthermore, bone marrow aspiration (BMA) revealed diluted aspirate containing only a small number of cells, including mature granulocytes, segmented neutrophils, mature lymphocytes, a few normoblasts, and occasional megakaryocytes. Blast cells were 1% and plasma cells were 0%.

Thrombophilia workup showed positivity for lupus anticoagulant, anti-cardiolipin antibodies, and anti- β 2GPI antibodies, consistent with triple-positive APS. Antibody levels were considered to fall within the moderate-positive titers classification. This was repeated 12 weeks later to confirm the persistent elevation in antibodies. Further details on the thrombophilia work-up can be found in (Table 3). SLE was excluded based on negative antinuclear antibody (ANA), negative anti-double-stranded deoxyribonucleic acid (dsDNA) antibody, and normal C3 and C4 levels. Duplex ultrasound of the bilateral lower limbs showed the majority of the veins to be non-compressible over an iso-echoic thrombus with central canalization, consistent with the presence of old DVTs. A virology panel for hepatitis C, hepatitis B, and HIV was all negative.

Table 1: Lab investigations of the patient at the time of admission

Parameter	Result	Reference range
Hemoglobin	9.7 g/dL	(13 – 17)
Hematocrit	29.2 %	(40 – 52)
Mean Corpuscular Volume	78.1 fL	(76 – 96)
Mean Corpuscular Hemoglobin	26.1 pg	(26 – 32)
Mean Corpuscular Hemoglobin Concentration	33.2 g/dL	(33 – 37)
Red blood cells	$3.74 \times 10^6/\mu\text{L}$	(4.5 – 5.9)
Platelets count	$15 \times 10^3/\mu\text{L}$	(150 – 450)
White Blood Cell	$5.2 \times 10^3/\mu\text{L}$	(4 – 11)
Basophil	0 %	(0 – 1)
Eosinophil	0 %	(1 – 6)
Neutrophil	67.0 %	(40 – 70)
Lymphocyte	24 %	(20 – 45)
Monocyte	9 %	(2 – 8)
Urea	113 mg/dL	(15 – 45)
Serum creatinine	2.5 mg/dL	(0.7 – 1.4)
Albumin-creatinine ratio	1233	(< 70)
Glomerular filtration rate	46 mL/min/1.73 m ²	(> 90)
Cystatin C	1.68 mg/dL	(0.71 – 1.21)
Total serum bilirubin	0.6 mg/dL	(0.3 – 1.2)
Direct serum bilirubin	0.15 mg/dL	(0.1 – 0.3)
Lactate dehydrogenase	200 units	(135 – 225)
Prothrombin time	13.3 seconds	(11.3 – 13.2)
International normalized ratio	1.18	
Partial thromboplastin time	53.5 seconds	(Up to 40)

Table 2: Urine analysis findings

Parameter	Result	Reference range
Pus cells	2–4	(0 – 5)
Red blood cells	50–60	(0 – 3)
Hyaline casts	Present	None
Dysmorphic RBCs	Absent	None
Urinary protein	163 mg/dL	
Urinary creatinine	39 mg/dL	
Protein-to-creatinine ratio	4.12	(Up to 0.2)

The patient was administered hydroxychloroquine 200 mg twice daily, prednisolone 20 mg once daily, and cyclophosphamide 600 mg IV once weekly for two weeks, then 50 mg twice daily for two months. Regrettably, the patient did not respond to these treatments and subsequently complained of dizziness and fatigue. CBC revealed an alarming hemoglobin level of 5.7 g/dL and a WBC count of $4.7 \times 10^3/\text{mm}^3$.

Consequently, the patient underwent bone marrow biopsy two months after presentation, which showed extensive areas of bone marrow necrosis (BMN) with a few apoptotic cells (Figure 1).

Table 3: Thrombophilia work-up

Parameter	Result	Reference range
PCR for factor V Leiden	Positive for heterozygosity (R506Q)	
PCR for MTHFR gene mutation	Positive for homozygosity (C677T)	
PCR for prothrombin gene mutation	Negative	
Protein C	111.0 %	70 - 140
Protein S	101.8 %	59 - 118
Antithrombin III	97.6 %	70 - 125
Lupus anti-coagulant	3.5	Negative: 0.8 – 1.2
		Weak positive: 1.2 -1.5
		Moderate positive: 1.5 – 2.0
		Strong positive: > 2.0
Anti-cardiolipin IgG	39.8 U/ml	(Up to 10)
Anti-cardiolipin IgM	2.2 U/ml	(Up to 7)
B2 glycoprotein IgG	16.5 U/ml	Negative: < 5
		Equivocal: 5- 8
		Positive: > 8
B2 glycoprotein IgM	1.7 U/ml	Negative: < 5
		Equivocal: 5- 8
		Positive: > 8

MTHFR, methylene tetrahydrofolate reductase

Intratrabeular hematopoietic spaces were preserved, exhibiting erythroid and granulocytic hyperplasia. Bone marrow sections also demonstrated multiple small granulomas. Subsequently, the patient was administered pulse dexamethasone and rituximab 375 mg/m² weekly for four doses. Unfortunately, the patient passed away as a result of septic shock secondary to pneumonia. This came four months after the initiation of immunosuppressive therapy and two months after being diagnosed with BMN.

3. Discussion

To the best of our knowledge, this is only the third case in the literature of BMN in APS, highlighting the rarity of this presentation. Interestingly, the two previous case reports were published in 1995 and 1997 [12, 13]. This case report is published more than 25 years later, further underscores its significance. This male patient with a history of recurrent arterial and venous thromboembolism presented to our hospital with painful non-healing ulcers and bilateral lower limb edema. Thrombophilia work-up was consistent with APS, which was further supported by a positive family history. Upon failing to respond to treatment, a bone marrow biopsy confirmed the diagnosis of BMN. Unfortunately, the patient passed away.

There is very limited data in the literature on the epidemiology of APS in Egypt. Even when present, they typically feature small

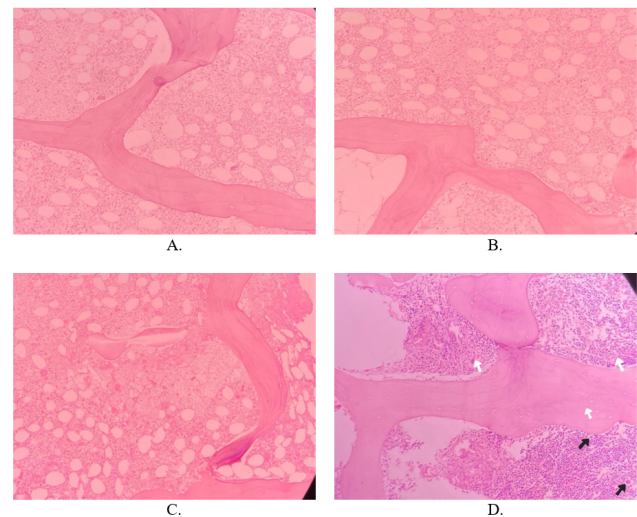

**Figure 1:** Bone marrow biopsy showing bone marrow necrosis.

Images A-C show several intratrabeular spaces showing bone marrow necrosis characterized by loss of cellular details with indistinct cellular borders and nuclear pyknosis with deposition of eosinophilic amorphous debris. In image D, the white arrows point to intertrabecular spaces with erythroid and granulocytic hyperplasia and few megakaryocytes, and the black arrows point to megakaryocytes.

cohorts that lack diverse characteristics, making it difficult to conclude. In a study by Morad et al, one of the few studies in the literature on APS in an Egyptian cohort, 91.7% of patients were females, and 80% of patients had secondary APS [14]. Another study by Abd El-Moniem et al showed similar characteristics with 91.2% females and 71.6% secondary APS [15]. Thus, the incidence of primary APS in male patients in Egypt remains poorly studied, further emphasizing the significance of this case study. This case report highlights the urgent need for further research and country-specific data to address this knowledge gap, thereby enhancing future management. Adding to the rarity of this presentation, BMN in Egyptian patients has been rarely reported. After a thorough review of the literature, only one study has explored BMN in Egypt [16]. Elgamel et al examined 5,043 bone marrow biopsies of cancer patients at the National Cancer Institute to assess the prevalence of BMN [16]. Fifteen of the 5,043 biopsies featured BMN, resulting in a prevalence of 0.3% [16]. They reported an association between BMN and poor prognosis, with none of the patients surviving beyond 6 months from the time of BMN diagnosis [16]. No other studies have examined BMN in Egypt. Thus, this presents the first case report of BMN in Egypt in the literature. It is also the first study examining BMN due to a benign etiology in Egypt.

In 1995, Bulvik et al published the first case report of BMN in a patient with APS [12]. The patient responded to treatment with methylprednisolone [12]. Interestingly, although SLE had been previously excluded, this patient later developed positive ANA and anti-Smith antibodies [12]. Despite not meeting the diagnostic criteria for SLE, the patient was considered to be “lupus-like” [12]. The authors inferred that the high antibody titers in this patient may have had a role in the pathogenesis of BMN [12]. In 1997, a second case report was published by Paydas et al on a 27-year-old female [13]. The patient had pancytopenia refractory to treatment with steroids and plasma exchange [13]. Despite testing negative for ANA and anti-dsDNA antibodies, investigations were positive for anti-SM antibodies [13].

Table 4: Literature comparison table of cases of BMN in APS

Study ID	Gender/Age	Geographic location	APS type	Antibody levels	Treatment	Outcome
Badra 2025 (this case)	M/32	Egypt	Triple-positive APS ANA & anti-dsDNA negative.	Moderate positive titers Anti-cardiolipin IgG: 39.8 U/ml Anti-cardiolipin IgM: 1.7 U/ml	Hydroxychloroquine, prednisolone, & cyclophosphamide. Then rituximab & dexamethasone.	No response to treatment. Death due to septic shock.
Paydas 1997 [13]	F/27	Turkey	Not specified ANA & anti-dsDNA antibodies negative, but anti-SM antibody positive.	Anti-cardiolipin IgG: 215 U/I Anti-cardiolipin IgM: 48 U/I	Steroids, transfusion, & plasma exchange.	Pancytopenia did not respond. The patient discharged herself.
Bulvik 1995 [12]	F/23	South Africa	Not specified Later became ANA & anti-Smith antibodies positive.	High antibody titers	Methylprednisolone	The patient responded to treatment.

BMN, bone marrow necrosis; APS, antiphospholipid syndrome

(Table 4) compares the three cases of BMN in APS, providing insight into demographics, management, and outcomes. Although our case is similar, it features a male patient. The patient's history of bilateral DVTs, pulmonary embolism, and myocardial infarction provided valuable insight into the severity of the patient's manifestations. The antibody titers in our patient were not as high as those reported in the two previous case reports (Table 3) and (Table 4), suggesting that the pathogenesis of BMN in patients with APS may not be solely explained by high antibody titers. Unfortunately, our patient did not respond to treatment and passed away shortly after being diagnosed with BMN. This is in line with the poor prognosis that has been reported with BMN due to other etiologies [16, 8].

BMN may be suspected in patients with bone pain, fever, cytopenias, and elevated LDH – all of which are non-specific findings, presenting a diagnostic challenge [17]. Thus, clinical findings alone are insufficient and warrant further investigations [17]. Our patient had fever, anemia, thrombocytopenia, and elevated LDH, consistent with BMN. Bone marrow biopsy can confirm the presence of BMN [17]. It shows necrotic areas with disrupted bone marrow architecture, eosinophilic debris, and ghost cells [17]. These features were seen in our patient. Upon diagnosing BMN, thorough history-taking, clinical examination, and investigations are necessary to identify the underlying cause, if it was not already known [17]. In patients with BMN, the treatment is aimed at the underlying primary disorder. Despite treatment attempts, it carries an extremely poor prognosis and is rapidly fatal in most cases, consistent with what was seen in this case as well [18].

This case report of BMN in a male patient with APS is of significance due to the rarity of this association. However, it is not possible to establish a cause-and-effect relationship or draw conclusive findings from a single case report. Another potential limitation is the temporal association between cyclophosphamide and BMN, suggesting the possibility of cyclophosphamide-induced bone marrow toxicity. Alternative causes for bone marrow necrosis in this patient include drugs, infections, and other autoimmune diseases [17]. The poorly understood pathogenesis of both BMN and APS further hinders our ability to fully comprehend the presented case. More case reports from clinicians who come across BMN in patients with APS can help broaden our understanding of the pathogenesis, presentation, management, and outcomes. Each case

report will provide a unique perspective that, together, contributes to our overall understanding of this rare complication.

4. Conclusions

BMN is an extremely rare complication of APS. We present the third reported case of BMN in a patient with APS. Unfortunately, the patient did not respond to treatment attempts and passed away two months after the BMN diagnosis. More case reports are needed to better understand this association.

Conflicts of Interest

The authors declare that they have no conflicts of interest.

Funding Source

This research received no external funding.

Acknowledgments

None

Informed consent

We obtained written informed consent for publication from the patient.

Large Language Model

None

Authors Contribution

MAH, MB contributed to the original draft writing. DAN supervised the project. MS administered the project. Reviewing and editing were performed by MAH, MB, MS, and NS. All authors read and approved the final content.

Data Availability

The data supporting the findings of this case report are included within the article and its supplementary materials. Additional de-identified information may be made available upon reasonable request from the corresponding author.

References

- Sammaritano LR. Antiphospholipid syndrome. *Best Pract Res Clin Rheumatol.* 2020;34(1):101463. [PMID: 31866276, <https://doi.org/10.1016/j.berh.2019.101463>].
- Truglia S, Capozzi A, Mancuso S, Manganelli V, Rapino L, Riitano G, et al. Relationship Between Gender Differences and Clinical Outcome in Patients With the Antiphospholipid Syndrome. *Front Immunol.* 2022;13:932181. [PMID: 35860235, PMCID: PMC9289158, <https://doi.org/10.3389/fimmu.2022.932181>].
- Bustamante JG, Goyal A, Rout P, Singhal M. In: *Antiphospholipid Syndrome*. Treasure Island (FL): StatPearls Publishing Copyright © 2025, StatPearls Publishing LLC.; 2025. [PMID: 28613698, PMCID: PMCID].
- Gaspar P, Sciascia S, Tektonidou MG. Epidemiology of antiphospholipid syndrome: macro- and microvascular manifestations. *Rheumatology (Oxford).* 2024;63(SI):SI24-36. [PMID: 38320589, PMCID: PMC10846913, <https://doi.org/10.1093/rheumatology/kead571>].
- Vandeveld A, Devreese KMJ. Laboratory Diagnosis of Antiphospholipid Syndrome: Insights and Hindrances. *J Clin Med.* 2022;11(8). [PMID: 35456258, PMCID: PMC9025581, <https://doi.org/10.3390/jcm11082164>].
- Garcia D, Erkan D. Diagnosis and Management of the Antiphospholipid Syndrome. *N Engl J Med.* 2018;378(21):2010-21. [PMID: 29791828, <https://doi.org/10.1056/NEJMra1705454>].
- Cohen H, Cuadrado MJ, Erkan D, Duarte-Garcia A, Isenberg DA, Knight JS, et al. 16th International Congress on Antiphospholipid Antibodies Task Force Report on Antiphospholipid Syndrome Treatment Trends. *Lupus.* 2020;29(12):1571-93. [PMID: 33100166, PMCID: PMC7658424, <https://doi.org/10.1177/0961203320950461>].
- Luan C, Zhao H, Ding Y. Bone marrow necrosis: Facts, controversies, and perspective. *Int J Lab Hematol.* 2024;46(5):770-6. [PMID: 38923828, <https://doi.org/10.1111/ijlh.14335>].
- Conrad ME. Bone marrow necrosis. *J Intensive Care Med.* 1995;10(4):171-8. [PMID: 10155181, <https://doi.org/10.1177/088506669501000403>].
- Wool GD, Deucher A. Bone marrow necrosis: ten-year retrospective review of bone marrow biopsy specimens. *Am J Clin Pathol.* 2015;143(2):201-13; quiz 306. [PMID: 25596246, <https://doi.org/10.1309/AJCP0TN1MCMOLMPK>].
- Badar T, Shetty A, Bueso-Ramos C, Cortes J, Konopleva M, Borthakur G, et al. Bone marrow necrosis in acute leukemia: Clinical characteristic and outcome. *Am J Hematol.* 2015;90(9):769-73. [PMID: 26017166, PMCID: PMC4546505, <https://doi.org/10.1002/ajh.24074>].
- Bulvik S, Aronson I, Ress S, Jacobs P. Extensive bone marrow necrosis associated with antiphospholipid antibodies. *Am J Med.* 1995;98(6):572-4. [PMID: 7778573, [https://doi.org/10.1016/s0002-9343\(99\)80016-3](https://doi.org/10.1016/s0002-9343(99)80016-3)].
- Paydas S, Kocak R, Zorludemir S, Baslamisli F. Bone marrow necrosis in antiphospholipid syndrome. *J Clin Pathol.* 1997;50(3):261-2. [PMID: 9155683, PMCID: PMC499827, <https://doi.org/10.1136/jcp.50.3.261>].
- Morad CS, Fayed D, Mahmoud M, Aboud FM. Primary and secondary antiphospholipid syndrome characteristics in an Egyptian cohort. *The Egyptian Rheumatologist.* 2022;44(4):373-6. [<https://doi.org/10.1016/j.ejr.2022.07.006>].
- El-Moniem GA, El-Garf K, Sobhy N, Elmaghraby S. Characterization of the Clinical and Laboratory Features of Primary and Secondary Antiphospholipid Syndrome in a Cohort of Egyptian Patients. *Curr Rheumatol Rev.* 2020;16(4):304-10. [PMID: 31951187, <https://doi.org/10.2174/1573397116666200116095734>].
- Elgamal BM, Rashed RA, Raslan HN. Prevalence of bone marrow necrosis in Egyptian cancer patients referring to the National Cancer Institute. *J Egypt Natl Canc Inst.* 2011;23(3):95-9. [PMID: 22776813, <https://doi.org/10.1016/j.jnci.2011.09.007>].
- Deucher A, Wool GD. How I investigate bone marrow necrosis. *Int J Lab Hematol.* 2019;41(5):585-92. [PMID: 31424633, <https://doi.org/10.1111/ijlh.13091>].
- Cabral TCS, Fernandes CM, Lage LAC, Zerbini MC, Pereira J. Bone marrow necrosis: literature review. *Jornal Brasileiro de Patologia e Medicina Laboratorial.* 2016. [<https://doi.org/10.5935/1676-2444.20160031>].